#### Letters to the Editor

Plasmacytoma of the pancreas is a rare entity and continues to be the subject of many studies. In patients with multiple myeloma and focal or diffuse enlargement of the pancreas, the hypothesis of plasmacytoma should be considered, thus avoiding delayed diagnosis.

# REFERENCES

- Hue SS, Azhar R. Plasmacytoma of the pancreas: an unusual manifestation of multiple myeloma. Singapore Med J. 2013;54:e105–7.
- 2. Smith A, Hal H, Frauenhoffer E. Extramedullary plasmacytoma of the pancreas: a rare entity. Case Rep Radiol. 2012;2012:798264.
- Hatem M, So B, Gray R, et al. Plasmocytoma presented as pancreatic head mass. Radiol Case Rep. 2015;10:81–7.
- 4. Pallavi R, Ravella PM, Popescu-Martinez A. An unusual pancreatic

# A rare case of pneumorrhachis accompanying spontaneous pneumomediastinum

## Dear Editor,

A 7-year-old female with dyspnea and edema of the neck, accompanied by a cough, was treated at another facility, where anti-inflammatory drugs and an inhaler were prescribed. The patient evolved to worsening of the dyspnea and cough, in addition to intercostal retraction and increased neck volume. She presented to our facility in satisfactory general health. On physical examination, the oropharynx showed no alterations, although there was bilateral edema of the neck and periorbital area, together with diminished breath sounds, sparse wheezing, respiratory rate of 30 breaths/min, intercostal retraction, and subcutaneous crackles on anterior/posterior thoracic palpation, without Hamman's sign. A chest X-ray obtained at admission (Figure 1) showed pneumomediastinum and extensive subcutaneous emphysema. She underwent computed tomography (CT) of the chest (Figure 2), which revealed pneumorrhachis, a rare finding. The patient remained in the hospital for five days under supportive care, and there was complete remission of symptoms.

Spontaneous pneumomediastinum, also known as Hamman's syndrome, is an uncommon condition in medical practice, occurring in approximately 1/30,000 hospital admissions<sup>(1)</sup>

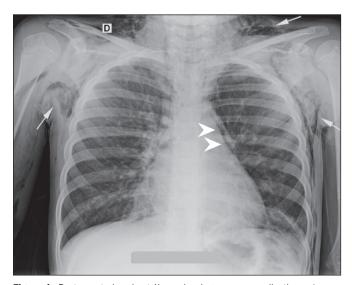

Figure 1. Posteroanterior chest X-ray showing pneumomediastinum (arrowheads), together with extensive subcutaneous emphysema in the supraclavicular and axillary regions (arrows).

mass: a case report and literature review. Transl Gastrointest Cancer. 2014;3:106–10.

- Hiller N, Goitein O, Ashkenazi YJ. Plasmacytoma of the pancreas. Isr Med Assoc J. 2004;6:704–5.
- Wilson TE, Korobkin M, Francis IR. Pancreatic plasmacytoma: CT findings. AJR Am J Roentgenol. 1989;152:1227–8.

Camila Soares Moreira de Sousa<sup>1</sup>, Carla Lorena Vasques Mendes de Miranda<sup>1</sup>, Marcelo Coelho Avelino<sup>2</sup>, Breno Braga Bastos<sup>3</sup>, Ilan Lopes Leite Mendes<sup>1</sup>

1. Med Imagem – Radiologia, Teresina, PI, Brazil. 2. Hospital de Urgência de Teresina Prof. Zenon Rocha, Teresina, PI, Brazil. 3. UDI 24 horas – Radiologia, Teresina, PI, Brazil. Mailing address: Dra. Camila Soares Moreira de Sousa. Med Imagem – Radiologia. Rua Paissandu, 1862, Centro. Teresina, PI, Brazil, 64001-120. E-mail: camilasoares\_@hotmail.com.

http://dx.doi.org/10.1590/0100-3984.2016.0052

and in only 1% of asthma cases<sup>(2)</sup>. Its main causes are intense physical exercise, labor (of childbirth), pulmonary barotrauma, diving to great depths, severe paroxysmal coughing, vomiting, asthma, inhalation of narcotics, bronchial asthma, and a slender body type<sup>(1,2)</sup>.

The pathophysiological hallmark of Hamman's syndrome is alveolar overdistension and rupture, which results from high intra-alveolar pressure, low perivascular pressure, or both. After the initial event, the air freely penetrates the mediastinum during the respiratory cycle, in order to balance the pressure gradients<sup>(3,4)</sup>.

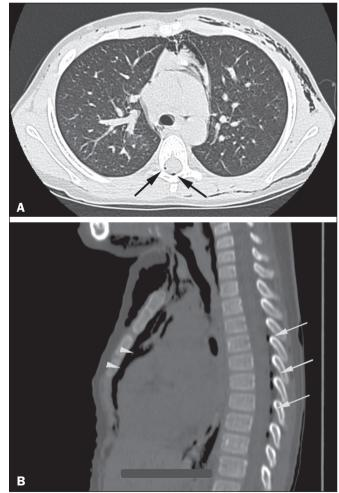

Figure 2. CT of the chest in the axial (A) and sagittal (B) planes showing pneumorrhachis (arrows) and mediastinal emphysema (arrowheads).

#### Letters to the Editor

Known triggers include acute exacerbation of asthma and situations requiring the Valsava maneuver<sup>(4)</sup>.

The combination of spontaneous pneumomediastinum and pneumorrhachis is extremely rare<sup>(5,6)</sup>. Possible causes of pneumorrhachis include use of the drug ecstasy, abscesses, asthma attacks, coughing fits, violent vomiting, epidural anesthesia, lumbar puncture, and thoracic or vertebral surgery or trauma<sup>(7,8)</sup>. In extremely rare cases, meningitis or pneumocephalus can occur<sup>(7)</sup>. Pneumorrhachis typically occurs directly, when atmospheric air reaches the epidural space by means of a needle or a penetrating wound from the spine, although it can occur indirectly, as in bronchial asthma. In the case of bronchial asthma, air from the rupture of a peripheral pulmonary alveolus leaks into the pulmonary perivascular interstitium and follows the path of least resistance of the mediastinum to the fascia of the neck. Due to the absence of fascial barriers, air crosses the neural foramen and deposits in the epidural space. In either situation, pneumorrhachis is usually asymptomatic and disappears spontaneously within a few weeks.

Whereas CT allows direct visualization of the presence of air in the affected compartment(s), X-rays can reveal signs typical of pneumomediastinum, produced when the air leaving the mediastinum delineates the normal anatomical structures. Such signs include subcutaneous emphysema, the "sail sign" of the thymus, pneumopericardium, the "ring-around-the-artery" sign, the "continuous diaphragm" sign, and the "double bronchial wall" sign<sup>(3)</sup>.

# Terson's syndrome: an important differential diagnosis of subarachnoid hemorrhage

### Dear Editor,

A 42-year-old female patient presented to the emergency room with severe headache and hypertensive urgency (blood pressure, 220/110 mmHg), progressing to left hemiparesis, right anisocoria, and a decreased level of consciousness, with a Glasgow Coma Scale score of 4. Computed tomography (CT) of the brain showed acute subarachnoid hemorrhage (Fisher grade 4), due to rupture of an aneurysm in the anterior circulation, toREFERENCES

- Lopes FPL, Marchiori E, Zanetti G, et al. Pneumomediastino espontâneo após esforço vocal: relato de caso. Radiol Bras. 2010;43:137–9.
- Bote RP, Moreno AM, Núñez JMF, et al. Enfisema epidural associado a traumatismo torácico grave. Emergencias. 2008;20:70–1.
- Fatureto MC, Santos JPV, Goulart PEN, et al. Pneumomediastino espontâneo: asma. Rev Port Pneumol. 2008;14:437–41.
- 4. van Veelen I, Hogeman PHG, van Elburg A, et al. Pneumomediastinum: a rare complication of anorexia nervosa in children and adolescents. A case study and review of the literature. Eur J Pediatr. 2008;167:171–4.
- Nascimento J, Gomes M, Moreira C, et al. Caso radiológico. Nascer e Crescer. 2012;21:153–4.
- Alves GRT, Silva RVA, Corrêa JRM, et al. Pneumomediastino espontâneo (síndrome de Hamman). J Bras Pneumol. 2012;38:404–7.
- Aribas OK, Gormus N, Aydogdu Kiresi D. Epidural emphysema associated with primary spontaneous pneumothorax. Eur J Cardiothorac Surg. 2001;20:645–6.
- Araujo MS, Fernandes FLA, Kay FU, et al. Pneumomediastino, enfisema subcutâneo e pneumotórax após prova de função pulmonar em paciente com pneumopatia intersticial por bleomicina. J Bras Pneumol. 2013;39:613–9.

#### Luciana Mendes Araújo Borem<sup>1</sup>, Dimitrius Nikolaos Jaconi Stamoulis<sup>2</sup>, Ana Flávia Mundim Ramos<sup>2</sup>

1. Santa Casa de Montes Claros, Montes Claros, MG, Brazil. 2. Universidade Federal do Triângulo Mineiro (UFTM), Uberaba, MG, Brazil. Mailing address: Dr. Dimitrius Nikolaos Jaconi Stamoulis. Departamento de Radiologia e Diagnóstico por Imagem – UFTM. Avenida Getúlio Guaritá, 130, Nossa Senhora da Abadia. Uberaba, MG, Brazil, 38025-250. E-mail: dimitriusss@hotmail. com.

http://dx.doi.org/10.1590/0100-3984.2015.0031

gether with signs of bilateral intraocular hemorrhage (Figure 1). Those findings are consistent with a diagnosis of Terson's syndrome.

Terson's syndrome was initially described as vitreous hemorrhage secondary to acute subarachnoid hemorrhage, although recent studies have shown that it can also result from traumatic brain injury or even nontraumatic intracerebral hemorrhage<sup>(1)</sup>. Originally described in 1900 by Albert Terson, the syndrome has an incidence of 2.6-27.0% in the context of subarachnoid hemorrhage due to a ruptured aneurysm<sup>(2-4)</sup>. Although the etiology of the syndrome is controversial, it has been attributed to a

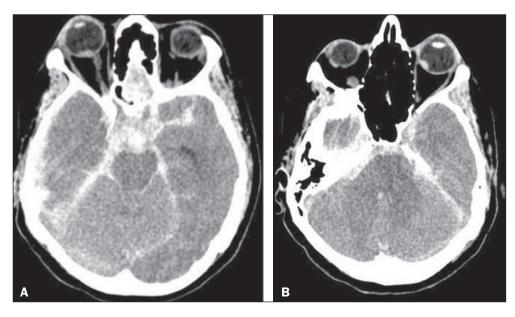

Figure 1. A: CT scan showing signs of subarachnoid hemorrhage and right intraocular hemorrhage, as a spontaneously hyperattenuating focus in the posterior portion of the right globe. B: CT scan showing left intraocular hemorrhage.